

## PAPER DETAILS

TITLE: Laboratory Parameters and Clinical Courses in Covid-19 Prognosis: Case Reports

AUTHORS: Mürüvvet AKÇAY ÇELİK

PAGES: 180-185

ORIGINAL PDF URL: <https://dergipark.org.tr/tr/download/article-file/2007868>

# Laboratory Parameters and Clinical Courses in Covid-19 Prognosis: Case Reports

Muruvvet Akcay Celik<sup>1</sup>

<sup>1</sup> Department of Pathology, Faculty of Medicine, Ordu University, Ordu, Turkey

Received:04 October 2021, Accepted: 13 December 2021, Published online: 25 February 2022  
© Ordu University Institute of Health Sciences, Turkey, 2022

## Abstract

Coronavirus disease 2019 (COVID-19) has spread rapidly around the world since the outbreak in Wuhan, Hubei Province, China in 2019. COVID-19 is an infection caused by the novel coronavirus SARS-CoV-2.

In case 1, there were low white blood cells. In case 2, mild lung involvement was observed on his chest computed tomography. In case 3, high levels of ferritin and procalcitonin in blood parameters were found remarkably. During the COVID-19 pandemic, symptoms and laboratory parameters differ from person to person. Timely diagnosis, isolation and initiation of necessary treatments are necessary to significantly reduce the risk of disease transmission. Several biomarkers have been identified that could potentially assist risk classification models to predict severe and deadly COVID-19.

**Keywords:** SARS-Cov-2, hematologic parameters, prognosis, COVID-19

**Suggested Citation:** Akcay Celik M. Laboratory Parameters and Clinical Courses İn Covid-19 Prognosis: Case Reports. Mid Blac Sea Journal of Health Sci, 2022;8(1):180-185.

Copyright@Author(s) - Available online at <https://dergipark.org.tr/en/pub/mbsjohs>

Content of this journal is licensed under a Creative Commons Attribution-NonCommercial 4.0 International License.



## Address for correspondence/reprints:

Muruvvet Akcay Celik

**Telephone number:** +90 505 561 36 01

**E-mail:** [drmakcaycelik@gmail.com](mailto:drmakcaycelik@gmail.com)

## INTRODUCTION

Virus infection with severe acute respiratory syndrome coronavirus-2 (SARS-CoV-2) can be asymptomatic or causes mild to severe symptomatic disease (1,2).

There is an incubation period of 1 to 14 days in the pathogenesis of COVID-19 (3-5).

COVID-19 symptoms include fatigue, mild chills, fever, sore throat, shortness of breath, dry cough, severe respiratory distress, and pulmonary

pneumonia (6,7). Especially in patients with severe disease, fatigue, myalgia or arthralgia, hepatic and renal dysfunction, leukopenia, thrombocytopenia, lymphocytopenia, and high inflammatory biomarkers, as well as respiratory failure, have been identified. Clinical studies have reported elevated liver enzymes in COVID-19 patients (8,9).

CT imaging changes are common in COVID-19 patients. Covid-19 involves bilateral multilobular subsegmental consolidation of the lungs in the early stages followed by multiple mottling and ground-glass opacity (10).

Hypersensitive troponin and higher levels of aspartate aminotransferase and a long with lymphopenia, leukopenia, thrombocytopenia and RNAemia, were observed in the blood laboratory profile of COVID-19 patients (1,11,12).

#### CASE-1

I am 41-year-old female. I have a history of severe atypical pneumonia about 1.5 years ago.

On November 10, 2020, I felt the first symptom of Covid-19 as fatigue in the evening in Ordu.

On November 11, 2020, I felt tiredness, weakness, mild chills. The real-time reverse transcriptase-polymerase chain reaction (RT-PCR) for SARS-CoV-2, performed by taking nasal and pharyngeal swabs was found to be positive. No lung involvement was observed in my chest X-rays, except for my previous lung sequelae (Figure 1).

Regarding hematologic parameters hematocrit and haemoglobin were normal, White blood cells (WBC) were detected low (WBC:  $2.70 \times 10^9$ /UL, normal range  $4.49-12.6 \times 10^9$  /UL), CRP washigh, (CRP: 6.3 mg/L, normal range 0-5 mg/L), aspartate aminotransferase (AST): 18 U/L (normal range 0-32

U/L), alanine aminotransferase (ALT): 9 U/L (normal range 0-33 U/L), ferritin was within normal limits.

I completed my treatment with favipiravir and anticoagulant drugs. When viewed 10 days after the initiation of treatment (on November 22, 2020), my ALT and AST values increased, AST: 59 U/L (normal range 0-32 U/L), ALT: 91 U/L (normal range 0-33 U/L), CRP was detected as 0.3mg / L (within normal range). On November 28, 2020, my hematological parameters are completely normalized (AST: 16 U/L, ALT: 29 U/L and others)



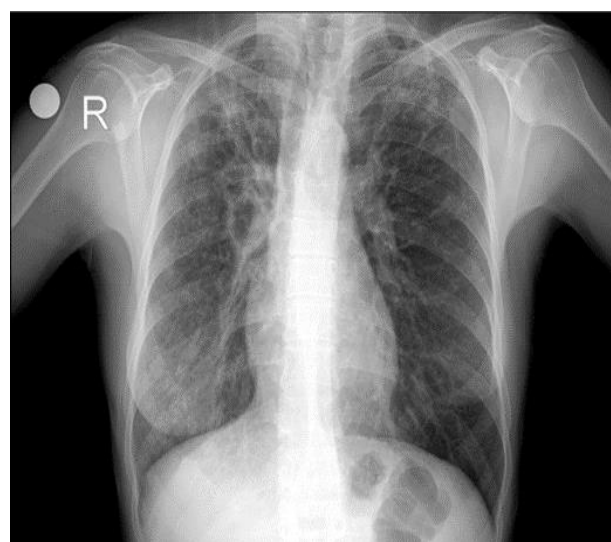

**Figure 1.** Image of previous lung sequelae

#### CASE-2

75-year-old my father, who has Parkinson's disease, showed symptoms simultaneously with me. On November 11, 2020, my father had complaints of weakness, tiredness and mild cough. RT-PCR test of my father who went to the hospital for testing was positive. His chest computed tomography (CT) showed mild bilateral ground-glass opacities associated with COVID-19 (Figure 2).



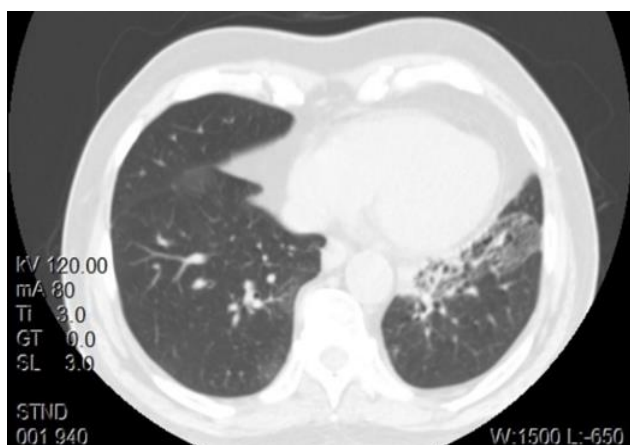

**Figure 2.** Mild bilateral ground-glass opacities

Despite his chronic illness, my father survived Covid-19 under home surveillance. My father was given only favipiravir and anticoagulant drugs. Fortunately, another problem was not observed.

### CASE-3

On November 12, 2020, the PCR test was positive in my husband, a 45-year-old healthy man. My husband's chest CT showed mild bilateral ground-glass opacities associated with COVID-19 (Figure 3).



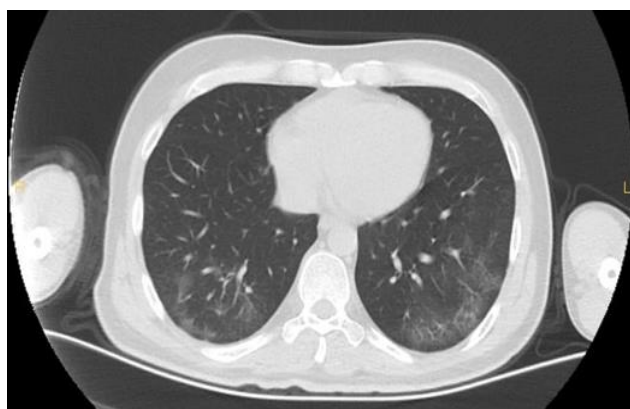

**Figure 3.** Mild bilateral ground-glass opacities

At first, only ferritin was detected abnormally in blood parameters. Ferritin:587 $\mu$ g/L (normal range 30-400  $\mu$ g/L). He was given the same medication (favipiravir and anticoagulant drugs). Despite the

high ferritin level, my husband initially had no symptoms. On November 17, 2020, ferritin was 747  $\mu$ g/L, erythrocyte sedimentation rate (ESR):29 (normal range 0-20), CRP was 0.7 mg/L (within normal limit), ALT:28 U/L, AST:23 U/L (within normal limits).

On November 20, 2020, ferritin and CRP were too high, (ferritin:1402  $\mu$ g/L, CRP: 73mg/L), ALT:97 U/L (normal range 0-33 U/L), AST:47 U/L (normal range 0-32 U/L).

On November 23, 2020, ferritin and CRP were too high, (ferritin:1517  $\mu$ g/L, CRP: 107.3mg/L), ALT:80 U/L (high), AST:39 U/L (high), WBC:11.44x10<sup>9</sup>/UL, PLT (platelet):130x10<sup>3</sup>/UL (normal range,150-450 x10<sup>3</sup>/UL).

Meanwhile, symptoms such as fever, mild chill, excessive sweating, myalgia, weakness, fatigue appeared. Temperature: 38.3 °C (100.9 °F). Leukocyte was found to be quite high in urine analysis, leukocyte>204.55 (normal range, 1-4) HPF, erythrocyte:2 (normal range, 1-4) HPF. Infection detected in urine and antibiotic treatment was given (as Ciprofloxacin 500mg).

On November 25, 2020, ferritin:1188  $\mu$ g/L, CRP: 108mg/L, ALT:45 U/L, AST:20 U/L. Prokalsitonin:0.495ng/mL (normal range, 0-0.046 ng/mL).

In urine, leukocyte:38 (1-4) HPF, erythrocyte:6 (1-4) HPF determined. There was a significant decrease in leukocyte in urine. The next day, symptoms began to regress.

On November 28, 2020, ferritin:1055  $\mu$ g/L, CRP: 24.7mg/L, ALT:52 U/L, AST:35 U/L. In urine, leukocyte:2 (1-4) HPF, erythrocyte:<1.14 (1-4) HPF determined.

On December 06, 2020, ferritin:1011 µg/L, CRP: 20mg/L, ALT:45 U/L, AST:20 U/L. WBC:6.33x10<sup>3</sup>/UL, PLT:283x10<sup>3</sup>/UL. In urine, leukocyte<1.14 (1-4) HPF, erythrocyte:<1.14 (1-4) HPF determined.

On December 10, 2020, ferritin:919 µg/L, CRP: 0.5mg/L, ALT:43 U/L, AST:20 U/L.

On December 17, 2020, ferritin:747 µg/L, CRP: 0.5mg/L, ALT:28 U/L, AST:23 U/L, ESR:29 (normal range, 0-20).

## DISCUSSION

Despite my (case 1) severe atypical pneumonia sequelae, my Covid-19 symptoms were mild. No lung involvement was observed in my chest X ray except for my previous lung sequelae.

Regarding hematologic parameters: hematocrit, haemoglobin, platelet count, D-dimer were normal. White blood cells (WBC) were detected low (WBC:2.70× 10<sup>9</sup> /L), (normal range: 4.49-12.6 /UL), CRP were detected high level, (CRP: 6.3 mg/L), (normal range: 0-5 mg/L). While WBC is generally expected to increase, WBC was found to be in a decreased value in my hematologic parameters.

Although my father with Parkinson's disease (case 2) had lung involvement, Covid-19 symptoms were mild. Mild cough, weakness and myalgia that started on the 3rd day after possible contact continued for about 2 days.

CT imaging changes are common in Covid-19 patients (10). Although mild lung involvement was found in case 2 and 3, no progress to severe pneumonia was observed.

According to Gutiérrez et al. Lymphopenia (<1000 cells / mL), neutrophilia (> 10,000 cells / mL), high C-reactive protein (> 10 mg / dl), elevated LDH

(> 350 IU / L), D-dimer (> 1 mg / ml), increases in hepatic transaminases, troponin and ferritin were determined as prognostic markers (13).

In case 3, a progressive increase in ferritin was detected after PCR positivity. When ferritin peaked in my husband's blood, his clinical symptoms peaked too.

Case 3 had a partial increase in procalcitonin level, procalcitonin: 0.495ng / mL (normal range: 0-0.046 ng / mL). This increase was supportive of the urinary tract infection detected as secondary infection with Covid-19.

According to literature findings, the presence of SARS-CoV-2 has rarely been shown in urine swabs of COVID-19 patients (8-14). The development of urinary tract infection in our COVID-19 patient (case 3) may be considered as a possible complication of COVID-19. Observing a significant increase in WBCs in severe Covid-19 may indicate a worsening clinical course. According to the literature (13), while the decreases are observed in lymphocytes, monocytes and eosinophils, the increase in WBC appears to be triggered by high neutrophils. Regarding immunological biomarkers, significantly increases were detected for serum ferritin and IL-6 in non-survivors compared to survivors. Therefore, it is recommended that both parameters be used to understand prognosis during hospitalization in COVID-19 patients.

These elevations, together with high CRP, indicate the development of a systemic inflammatory response syndrome, a severe form of the disease (15).

In hospitalized people with respiratory distress, clinicians should consider the WBC count, platelet count, lymphocyte count, serum ferritin level and IL-

6 as potential signs of progression to critical illness. Since procalcitonin is considered to be a marker of secondary bacterial infection commonly observed in non-survivors, it should be measured regularly (16,17).

Clinical symptoms were longer and more severe in case 3, therefore ferritin, CRP, ESR, procalcitonin were useful in clinical surveillance. Laboratory blood parameters differed in case 1 and case 3. Detailed blood tests were not performed for case 2, who was in a different city.

### CONCLUSION

During the COVID-19 pandemic, symptoms and laboratory tests differ from person to person. Timely diagnosis, isolation and initiation of necessary treatments are necessary to significantly reduce the risk of disease transmission. Several biomarkers have been identified that could potentially assist risk classification models to predict severe and deadly COVID-19.

As a result, it is thought that it will be useful to examine the WBC count, platelet count, lymphocyte count, serum ferritin level and IL-6 as markers for potential progression to critical disease in Covid-19 patients with respiratory distress.

**Ethics Committee Approval:** Approval was received for this study from the patient.

**Peer-review:** Externally peer-reviewed.

**Author Contributions:** Concept: MAC. Design: MAC., Literature Search: MAC. Data Collection and Processing: MAC. Analysis and/or Interpretation: MAC., Writing: MAC.

**Conflict of Interest:** No conflict of interest was declared by the author.

**Financial Disclosure:** The author declared that this study hasn't received no financial support.

### REFERENCES

- 1 Huang C, Wang Y, Li X, Ren L, Zhao J, Hu Y, Zhang L, et al. Clinical features of patients infected with 2019 novel coronavirus in Wuhan, China. *Lancet*. 2020;395:497- 506.
- 2 Chan JF, Yuan S, Kok KH, To KK, Chu H, Yang J, et al. A familial cluster of pneumonia associated with the 2019 novel coronavirus indicating person-to-person transmission: a study of a family cluster. *Lancet*. 2020;395(10223):514–23.
- 3 Kritas SK, Ronconi G, Caraffa A, Gallenga CE, Ross R, Conti P. Mast cells contribute to coronavirus-induced inflammation: new anti-inflammatory strategy. *J Biol Regul Homeost Agents*. 2020;34(1).
- 4 Lauer SA, Grantz KH, Bi Q, Jones FK, Zheng Q, Meredith HR, et al. The Incubation Period of Coronavirus Disease 2019 (COVID-19) From Publicly Reported Confirmed Cases: Estimation and Application. *Ann Intern Med*. 2020;172:577-582.
- 5 Wu Z, McGoogan JM. Characteristics of and important lessons from the coronavirus disease 2019 (COVID-19) outbreak in China: summary of a report of 72,314 cases from the Chinese Center for Disease Control and Prevention. *JAMA*. 2020;323:1239–42.
- 6 Guo Y, Huang YM, Huang J, Jin YZ, Jiang W, Liu PL, et al. Global health governance working group for COVID-19 outbreak, institute for global health and school of public health. (COVID-19 pandemic: global epidemiological trends and China's subsequent preparedness and responses). *Zhonghua Liuxingbingxue Zazhi*. 2020 March 13;41(5):643–648.

- 7 Sun P, Qie S, Liu Z, Ren J, Li K, Xi J. Clinical characteristics of 50466 hospitalised patients with 2019-nCoV infection. *J Med Virol.*2020;92(6):612-617.
- 8 Guan WJ, Ni ZY, Hu Y, Liang WH, Ou CQ, He JX, et al. Covid-19. Clinical characteristics of coronavirus disease 2019 in China. *N Engl J Med.* 2020;382:1708-20.
- 9 Zhang C, Shi L, Wang FS. Liver injury in COVID-19: Management and challenges. *Lancet Gastroenterol Hepatol.* 2020;5:428–30.
- 10 Chen J. Pathogenicity and transmissibility of 2019-nCoV-A quick overview and comparison with other emerging viruses. *Microb Infect.* 2020;22(2):69-71.
- 11 Bassetti M, Vena A, Giacobbe DR. The novel Chinese coronavirus (2019-nCoV) infections: challenges for fighting the storm. *Eur J Clin Investc, irf.* 2020;50(3):e13209.
- 12 Liu Y, Yang Y, Zhang C, Huang F, Wang F, Yuan J, et al. Clinical and biochemical indexes from 2019-nCoV infected patients linked to viral loads and lung injury. *Sci China Life Sci.* 2020;63(3):364-74.
- 13 Gutiérrez AB, Rodríguez-Morales AJ, NarváezMejía ÁJ, GarcíaPeña Á.A. Cortes Muñoz AJ, et al. Colombian consensus recommendations for diagnosis, Management and treatment of the infectionby SARS-CoV-2/COVID 19 in health care facilities-recommendations from expert's group based and informed on evidence. *Infectio.* 2020;24:1-102.
- 14 Wang L, Li X, Chen H,Yan S, Li D, Li Y, et al. Coronavirus disease 19 infectiondoes not result in acute kidney injury: an analysis of 116 hospitalized patients from Wuhan, China.*Am J Nephrol.* 2020;51:343-348.
- 15 Meduri GU, Headley S, Kohler G, Stentz F, Tolley E, et al. Persistent elevation of inflammatory cytokines predicts a poor outcome in ARDS. Plasma IL-1 beta and IL-6 levels are consistent and efficient predictors of outcomeover time. *Chest.* 1995;107:1062-73.
- 16 Henry BM, De Oliveira MHS, Benoit S, Plebani M and Lippi G, et al. Hematologic, biochemical and immunebiomarkerabnormalitiesassociatedwith severe illnessandmortality in coronavirus disease 2019 (COVID-19): a meta-analysis. *Clin Chem Lab Med.* 2020;58(7):1021-1028.
- 17 Furuta Y, Takahashi K, Kuno-Maekawa M, Sangawa H, Uehara S, Kozaki K, et al. Mechanism of action of T-705 against influenza virus. *Antimicrob. Agents Chemother.* 2005;49:981-986.